

CASE REPORT

AGE OF PATIENT	49 YRS
WOUND TYPE	DIABETIC FOOT ULCER
AGE OF THE WOUND	2 MONTHS (BEFORE SYNERHEAL TREATMENT)
WOUND LOCATION	RIGHT FOOT
CURRENT TREATMENT	SEESKIN AB & COLLAMYCIN

Day 1



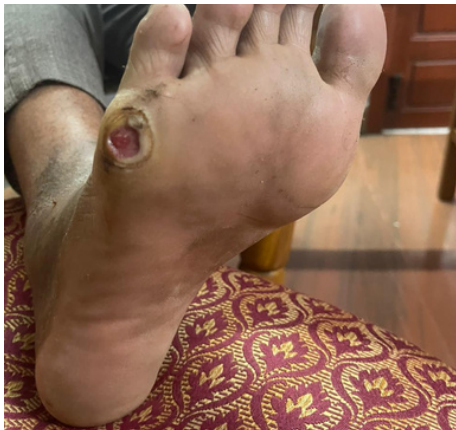

Day 9



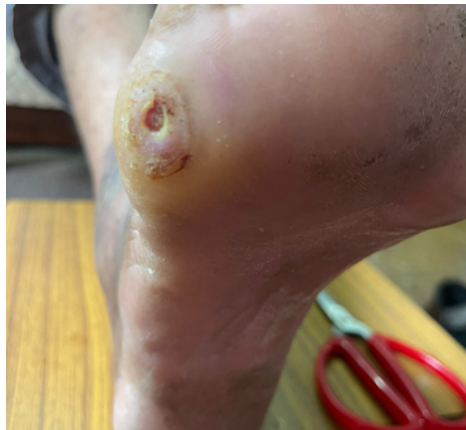

Day 28

