

CASE REPORT

AGE OF PATIENT	65 YRS
WOUND TYPE	VENOUS STASIS ULCER
AGE OF THE WOUND	1 YR (BEFORE SYNERHEALTREATMENT)
WOUND LOCATION	VERICOSE VEIN AT RIGHT ANKLE PART
CURRENT TREATMENT	SEESKIN AB & COLLAMYCIN

Day 1



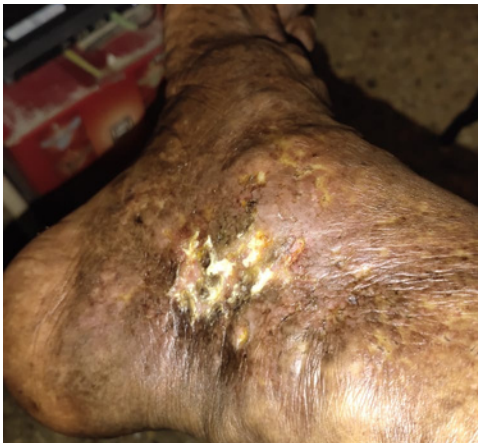

Day 15



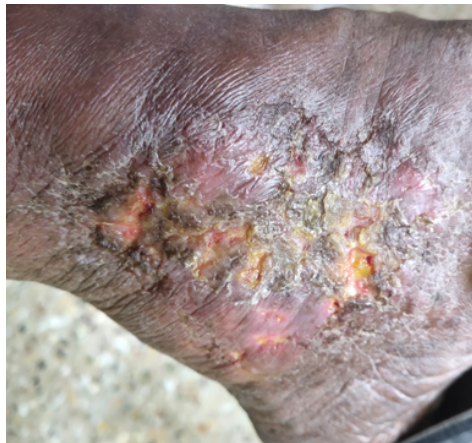

Day 30

