

DIABETIC FOOT ULCER

AGE OF THE PATIENT	64 YEARS
CO-MORBIDITIES	DIABETIC MELLITUS & LEPROSY HISTORY
AGE OF THE WOUND	6 YEARS (BEFORE SEESKIN TREATMENT)
WOUND TYPE	DIABATIC FOOT ULCER
WOUND LOCATION	RIGHT PLANTOR FOOT
CURRENT TREATMENT	SEESKIN PLUS
DRESSING CHANGE	4 DAYS INTERVAL
CONSULTANT	DR GURUMURTHY, RK MATH HOSPITAL, CHENNAI, INDIA



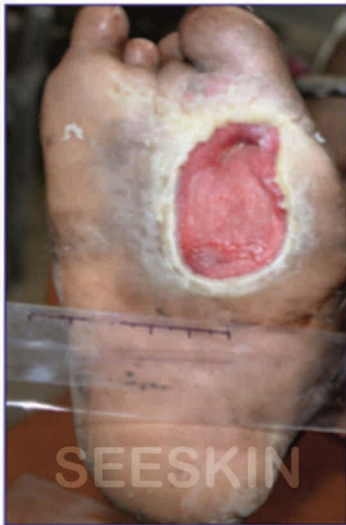

DAY 0



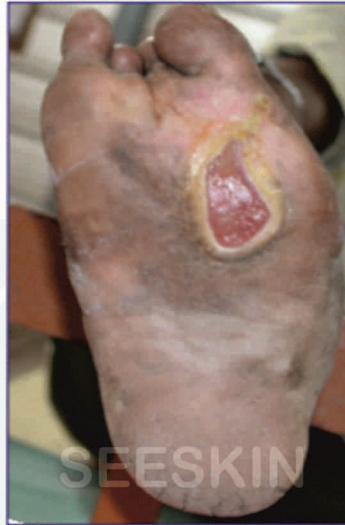

DAY 24



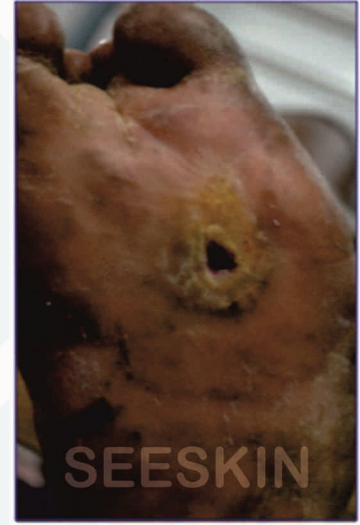

DAY 72

