

DIABETIC FOOT ULCER

AGE OF THE PATIENT 68 YEARS, MALE

CO-MORBIDITIES DIABETIC MELLITUS & HYPERTENSION

AGE OF THE WOUND 2 YEARS (BEFORE SEESKIN TREATMENT)

WOUND TYPE DIABETIC FOOT ULCER

WOUND LOCATION FOOT ULCER IN RIGHT INDEX TOE

CURRENT TREATMENT SEESKIN P

DRESSING CHANGE 4 DAYS INTERVAL

CONSULTANT DR ANBU, MK HOSPITAL, CHENNAI, INDIA



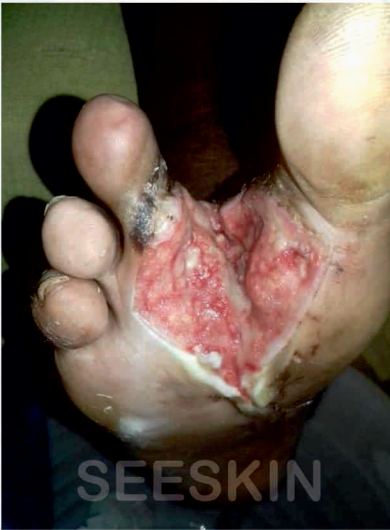

DAY 0



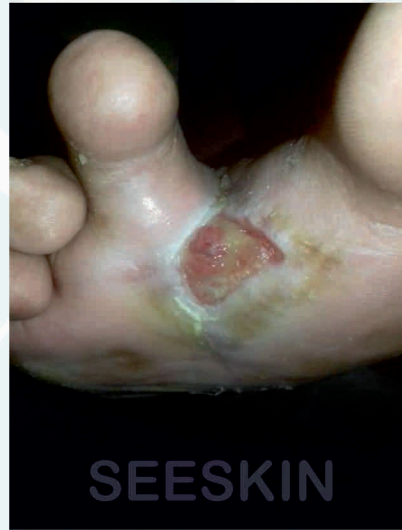

DAY 24



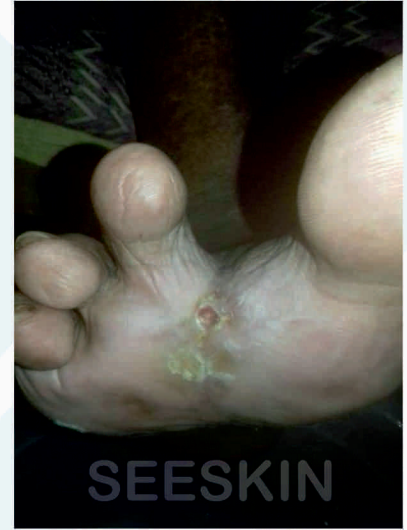

DAY 40

