

POST SURGICAL ULCER

AGE OF THE PATIENT	67 YEARS, MALE
CO-MORBIDITIES	DIABETIC MELLITUS
AGE OF THE WOUND	ACUTE (BEFORE SEESKIN TREATMENT)
WOUND TYPE	POST AMPUTATION WOUNDS
WOUND LOCATION	LEFT SIDE FOOT
CURRENT TREATMENT	SEESKIN P
DRESSING CHANGE	4 DAYS INTERVAL
CONSULTANT	DR ZUBAIR, ORTHOMED , CHENNAI, INDIA



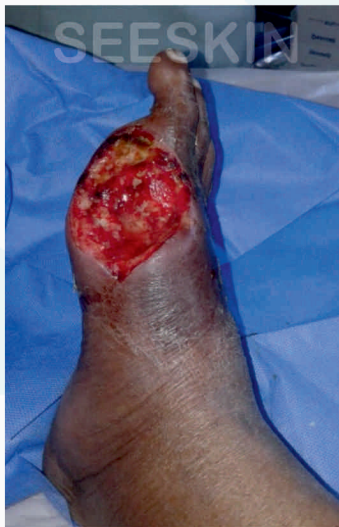

DAY 0



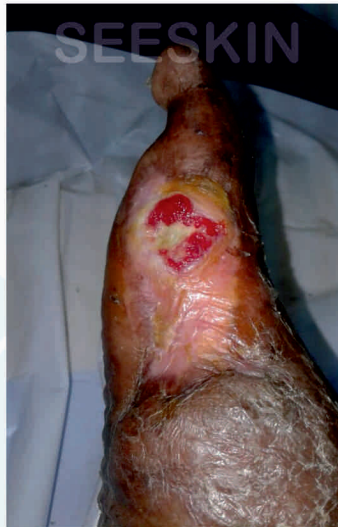

DAY 24



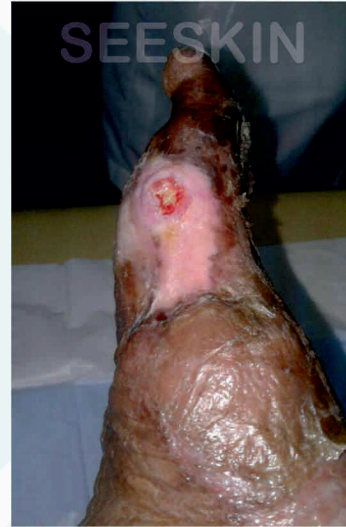

DAY 32

